https://scholar.valpo.edu/jmms/ https://proscholar.org/jmms/

Effects of the COVID-19 pandemic on clinical manifestations and therapeutic outcomes in acute endophthalmitis

Ana Maria Dascalu^{1,2}, Sanda Jurja³, Carmen Luminita Mocanu⁴, Cristina Alexandrescu^{1,2}, Daniela Stana², Madalina Totir^{1,2}, Ece Ergin², Corneliu Tudor^{1,5*}, Catalin Cicerone Grigorescu^{6*}, Dragos Serban^{1,5}, Laurentiu Simion^{1,7}, Dan Dumitrescu^{1,5}, Andrei Marin^{1,8}, Catalin Teodor Constantinescu⁹, Bogdan Mihai Cristea¹

¹ Carol Davila University of Medicine and Pharmacy, Faculty of General Medicine, Bucharest, Romania

- ² Emergency University Hospital of Bucharest, Department of Ophthalmology, Bucharest, Romania
- ³ Ovidius University, Faculty of Medicine, Constanta, Romania
- ⁴ Craiova University of Medicine and Pharmacy, Faculty of Medicine, Craiova, Romania
- ⁵ Emergency University Hospital Bucharest, Fourth Department of General Surgery, Bucharest, Romania
- ⁶ Titu Maiorescu University, Faculty of Medicine, Bucharest, Romania
- ⁷ Prof. Dr. Al. Trestioreanu Institute of Oncology, Department of Surgical Oncology, Bucharest, Romania
- ⁸ St. Ioan Emergency Clinical Hospital, Department of Plastic Surgery, Bucharest, Romania
- ⁹ Emergency County Hospital of Pitesti, Department of Urology, Pitesti, Romania

ABSTRACT

Endophthalmitis incidence and clinical characteristics was reported to change during Covid-19 pandemic, due to multiple influencing factors, such as prolonged lockdown periods, persistent immune suppression following Sars-Cov-2 infection, and mask wearing. We conducted a retrospective eight-year study, during January 2016 and December 2023, that aims to investigates the differences in terms of etiology, clinical characteristics and outcomes in cases with acute endophthalmitis, admitted before (2016-2019) and during Covid-19 pandemic (2020-2023). The two study subgroups were homogenous in term of age, gender distribution, associated comorbidities, and addressability. During Covid-19 pandemic there were significant delays in presentation (p=0.02), more cases of endogenous endophthalmitis (p=0.025), and patients presented a more intense systemic inflammatory reaction (p<0.01). Moreover, undiagnosed cases of diabetes were more frequent in pandemic group, and were associated with endogenous endophthalmitis (59.3% vs 16.6%, p<0.001). The were differences in etiology between the two subgroups, the first cases of hypervirulent Klebsiella pneumoniae endogenous endophthalmitis reported in our center. The outcomes were comparable in terms of hospital stay and rate of evisceration. However, the visual function was worse in the pandemic group, which may be correlated with the specific differences in etiology and delayed presentation. Early diagnosis and prompt initiation of large spectrum antibiotherapy are essential to preserve vision.

Introduction

Endophthalmitis is a rare, but devastating ocular condition, that is characterized by infection and colonization with microorganisms of the inner layers of the eyeball [1]. According to the entry site, it may be classified as exogenous, related to severe ocular surface infections,



Category: Original Research Paper

Received: February 16, 2024 Accepted: April 21, 2024 Published: October 30, 2024

Keywords:

endophthalmitis, COVID-19, outcomes, hypervirulent, Klebsiella pneumoniae, intravitreal antibiotherapy

*Corresponding authors:

Corneliu Tudor and Catalin Cicerone Grigorescu, Carol Davila University of Medicine and Pharmacy, Emergency University Hospital Bucharest, Fourth Department of General Surgery, Bucharest, Romania

 $E\text{-mail: } \underline{corneliu.tudor@umfcd.ro, } \underline{cicerone.grigorescu@prof.utm.ro}$

ocular trauma or recent surgery, or endogenous, a bloodborne metastatic infection from a distant site [2,3]. Unless early diagnosed and treated, it leads to severe visual impairment or even blindness [4,5].

Several reports found modified clinic-pathological characteristics in endophthalmitis during COVID-19 pandemic [6-8]. A multicenter study of Fortes et al. [6]

To cite this article: Dascalu AM, Jurja S, Mocanu CL, Alexandrescu C, Stana D, Totir M, Ergin E, Tudor C, Grigorescu CC, Serban D, Simion L, Dumitrescu D, Marin A, Constantinescu CT, Cristea BM. Effects of the COVID-19 pandemic on clinical manifestations and therapeutic outcomes in acute endophthalmitis. *J Mind Med Sci*. 2024;11(2):475-481. doi:10.22543/2392-7674.1554

found poorer outcomes in patients with endophthalmitis during pandemic, that may be partially explained by the delayed presentation associated with repeated lockdowns [8,9].

Moreover, several reports present endogenous endophthalmitis in critically ill Covid-19 patients in intensive care [7,9,10]. Abdelkader et al. [7] found that combined endophthalmitis and orbital cellulitis is a factor of poor visual prognosis in Covid-19 infected patients. Khatwani et al. [8] found an increased incidence of endophthalmitis during COVID-19 pandemic, possibly correlated with prolonged post-Covid immune suppression [8]. Another hypothesis is that high-dose corticosteroid therapy in the management of moderate and severe COVID-19 infection may lead to impaired immunity and endogenous endophthalmitis, either bacterial or fungal [10].

The presents study aims to investigates the differences in terms of etiology, clinical characteristics and outcomes in cases with acute endophthalmitis.

Materials and Methods

<u>Study design</u>

An 8-year retrospective study was carried out in the Ophthalmologic Department of Emergency University Hospital, between January 2016 and December 2023. All patients aged over 18 years, admitted with the diagnostic of acute endophthalmitis were included in the analysis. Demographic characteristics, clinical and paraclinical data, were extracted from patients' electronic records and surgical reports.

All patients were documented for age, sex, associated comorbidities, time elapsed from the onset, clinical exam at admission, imagistic and biological data, pathogen identification, therapy and outcomes. The term of acute postoperative endophthalmitis was defined according to the Endophthalmitis Vitrectomy Study (EVS) study as endophthalmitis with early onset, within 6 weeks from the initial surgery [11,12]. Patients with incomplete documentation. those with chronic postoperative endophthalmitis, and those re-admitted for chronic condition associated with a previously diagnosed acute endophthalmitis more than 30 days before were excluded from the analysis.

Based on the date of admission in our department, the study group was divided in a pre-pandemic subgroup (2016-2019) and a Covid-19 pandemic subgroup (2020-2023). The two subgroups were comparatively analyzed in terms of time from the onset, clinical presentation, identification of the pathogen, and therapeutic strategy. The outcomes were studied in terms of final visual acuity in the affected eye, rate of evisceration/enucleation, and the length of hospital stay.

Statistical analysis

Statistical analysis was performed with EasyMedStat (version 3.36; www.easymedstat.com), and Med Calc® Statistical Software (version 22.006 Med Calc Software Ltd., Ostend, Belgium). Continuous variables were expressed as mean (±SD) and discrete parameters as absolute numbers and relative (%) frequencies. Group comparability was assessed by comparing baseline demographic data and follow-up duration between groups. Normality and heteroskedasticity of continuous data were assessed with Shapiro-Wilk and Levene's test respectively. Continuous outcomes were compared with unpaired Student t-test, Welch t-test or Mann-Whitney U test according to data distribution. Correlations were assessed by Pearson's Chi-squared test and Fisher exact test for discrete variables. A p-value of <0.05 was considered statistically significant.

Results

During the 8-years inclusion period, a total number 56 patients were referred to our department for acute endophthalmitis, with a mean age of 65.4 ± 13.2 years. During the COVID-19 pandemic, the number of cases was higher (32 patients, 57.4%) compared to pre-pandemic group (24, 42.3%). There were not significant differences in terms of age, gender, addressability, or associated comorbidities between the 2 study groups. The comparative general data are presented in Table 1.

In our study, we found in a significant delayed presentation in COVID-19 pandemic group compared to pre-pandemic group (mean time: 8.69 vs 3.42 days, p=0.02), which may be correlated with difficulties in accessibility to ophthalmology services due to lock-down periods. Moreover, there were a significant higher rate of endogenous endophthalmitis during COVID-19 period (50% vs 26.3%, p=0.025), with more severe presentation, in terms of fever (p=0.008), associated exophthalmia (p=0.05) and impaired ocular motility (p=0.012).

Diagnosis of acute endophthalmitis was generally based on ophthalmological clinical findings and ocular echography. Clinical presentation showed a decreased visual acuity, varying from counting fingers (CF) to no light perception (no LP), conjunctival hyperemia, variable degrees of corneal edema and turbidity of aqueous humor. Hypopyon (69.6%) and seclusion papillae (67.8%) were considered a factor reflecting the severity of inflammation, and they were encountered with similar rate between the two subgroups (Table 2).

There were significant more cases with systemic inflammatory response and leukocytosis (p=0.03) in the COVID-19 pandemic group. Moreover, a higher rate of raised glycemic values were noticed in the pandemic group, while the differences in previously diagnosed diabetes were not significant between groups, which strongly suggests an associated ignored diabetes or prediabetes in these patients.

Parameter	Total group (n=56)	Pre-pandemic group (n=24)	Covid-19 Pandemic group (n=32)	p-value
Age	65.4±13.2	64.17 (± 17.98)	66.38 (± 8.86)	0.87
Gender (male, n; %)	26 (46.4%)	10 (41.6%)	16 (50%)	0.72
Rural area	36 (64.2%)	18 (75.0%)	18 (56.25%)	0.17
Diabetes	8 (14.3%)	2 (8.33%)	6 (18.75%)	0.44
Neoplasm (chemotherapy catheter)	4 (7.1%)	0 (0%)	4 (12.5%)	0.17
Chronic renal disease (with dialysis)	6 (10.7%)	4 (16.67%)	2 (6.25%)	0.32
History of recent ocular surgery (including intravitreal injections)	22 (39.2%)	10 (41.67%)	12 (37.5%)	0.78
History of recent ocular trauma	6 (10.7%)	4 (16.67%)	2 (6.25%)	0.32
Recent history of COVID-19 (<30 days)	2 (3.5%)	0 (0%)	2 (6.25%)	0.28
Time lapsed from onset to presentation	6.43 (±7.76)	3.42 (± 2.41)	8.69 (± 9.6)	0.02*
Location: • Bilateral • Right eye • Left eye	4 (7.1%) 32 (57.1%) 20 (35.7%)	0 (0.0%) 14 (58.33%) 10 (41.67%)	4 (12.5%) 18 (56.25%) 10 (31.25%)	0.19
Cause: • Endogenous • Exogenous	21 (37.5%) 35 (33.5%)	5 (26.3%) 19 (73.7%)	16 (50%) 16 (50%)	0.025*
Associated orbital cellulitis at admission	10 (17.8%)	2 (8.33%)	8 (25.0%)	0.16
Fever (at admission)	11 (19.6%)	1 (4.1%)	10 (33.3%)	0.008*
Exophthalmia	12 (21.4%)	2 (8.33%)	10 (31.25%)	0.05*
Impaired ocular motility	14 (25%)	2 (8.33%)	12 (40.0%)	0.012*

Table 1. General data of the patients included in the study group

Covid-19 Pandemic group Total group Pre-pandemic group Parameter p-value (n=56) (n=24) (n=32) BCVA at admission: • CF<1m 6 (10.7%) 2 (8.33%) 4 (12.5%) • HM 16 (28.5%) 0.118 8 (33.3%) 8 (25%) 10 (31.2%) • LP 18 (32.3%) 8 (33.3%) 16 (28.5%) 6 (25%) 10 (31.2%) • No LP IOP at admission Normal 24 (42.8%) 10 (41.6%) 14 (46.67%) 0.117 27 (48.3%) 16 (50%) • Hypertonicity 11 (45.8%) 5 (8.9%) 3 (12.5%) 2 (6.65%) • Hypotonicity 20 (35.7%) 14 (43.75%) 0.171 Chemosis 6 (25.0%) Keratic precipitates >0.99 24 (42.8%) 10 (41.67%) 14 (43.75%) 38 (69.6%) 18 (75%) 20 (62.5%) 0.47 Hypopyon Seclusio pupillae 38 (67.8%) 16 (66.6%) 22 (68.5%) 0.32 Ocular fundus • Obscured due to vitritis 54 (96.4%) 30 (93.7%) 0.5 24 (100%) • Vitreous haze, retinal hemorrhages 2(3.6%) 2 (6.3%) Ocular ultrasound exam (B-mode) • Intense vitreous echogenicity 53 (94.6%) 23 (95.8%) 30 (93.7%) 0.08 • Retinal detachment 12 (21.4%) 4 (16.6%) 8 (25%) • Localized collection 3 (5.3%) 1 (4.1%) 2 (6.25%) Culture for pathogen identification: • Conjunctival swab 36 (64.2%) 14 (58.33%) 22 (68.75%) 0.52 • Vitreous tap 14 (25%) 8 (33.33%) 6 (18.75%)

Table 2. Clinical and paraclinical findings in patients with endophthalmitis included in the study

soundle. suitsucaity significant

• Hemoculture	6 (10.7%)	2 (8.33%)	4 (12.5%)	
• Catheter culture	2 (3.57%)	0	2 (6.25%)	
• Hepatic abscess	3 (5.35%)	0	3 (9.3%)	
• Uroculture	2 (3.57%)	0	2 (6.25%)	
Pathogen:				
• Not identified	40 (71.4%)	16 (66.67%)	24 (80.0%)	0.01*
Cocobacillus	2 (3.5%)	2 (8.33%)	0 (0.0%)	
• Fungi	4 (7%)	4 (16.67%)	1 (3.1%)	
Klebsiella pneumoniae	4 (7%)	0 (0.0%)	4 (13.33%)	
• Pseudomonas	4 (7%)	2 (8.33%)	2 (6.67%)	
WBC (cells/mmc; mean±SD)	11.11 (±4.81)	10.66 (± 5.5)	12.15 (± 4.36)	0.138
WBC>10000 cells/mmc (n, %)	25 (44.6%)	7 (29.1%)	18 (56.2%)	0.03*
Fibrinogen (mg/dl; mean±SD)	413.78 (±169.78)	349.42 (± 138.0)	454.0 (± 179.82)	0.01*
Fibrinogen>400 mg/dl (n, %)	20 (35.7%)	4 (16.6%)	16 (50%)	0.009*
CRP (mg/dl; mean±SD)	3.46 ± 4.39)	2.02 (± 1.93)	4.36 (± 5.28)	0.1
CRP>0.5 mg/dl (n, %)	42 (75%)	14 (50%)	28 (87.5%)	< 0.001*
Glycemia (mg/dl; mean±SD	119.74 (±34.83)	104.0 (± 26.33)	130.56 (± 36.71)	0.006*
Glycemia >110 mg/dl	23 (41%)	4 (16.6%)	19 (59.3%)	0.001*
CT/IRM for involved orbit	10 (17.8%)	2 (8.33%)	8 (25%)	0.1

Footnote: BCVA: best corrected visual acuity; CF: counting fingers; HM: hand movement; LP: light perception; WBC: white blood cells; CRP: C-reactive protein; * statistically significant (p<0.05)

Various ultrasound findings have been reported in patients with endophthalmitis included in the study, including heterogeneous debris in the vitreous humor, increased vitreous density. In 3 (5,3%) cases of postoperative endophthalmitis, a limited collection of increased echogenicity was noticed behind the artificial lens. Retinal detachment due to tractional inflammatory membranes was encountered in 24.4% cases, and it was associated with poor visual outcome (Figure 1).

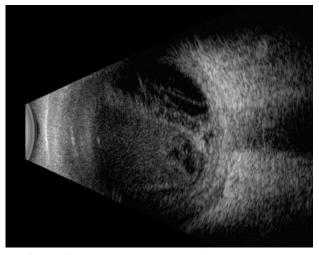

Figure 1. Ultrasound exam showing increased vitreous echogenicity and total retinal detachment

When infection was suspected to extend beyond the ocular globe limits, CT or IRM exam of the orbit was performed, to assess the presence of associated orbital abscess, or orbital cellulitis, perforation of the globe, panophthalmia, of possible intracranial extension of the infection (Figure 2).

In the absence of ocular risk factors for endophthalmitis, a detailed systemic examination was performed in each

patient to identify a possible cause of sepsis, including imagistic abdominal and thoracic examination and multiple microbiological culture from potential entry sites (catheter, uroculture, abscess fluid). However, the etiologic agent remained unidentified in 71.6% cases (66.67% vs 80%, respectively), which imposed an empiric large spectrum anti-bacterial and antifungal in both systemic and topic administration.

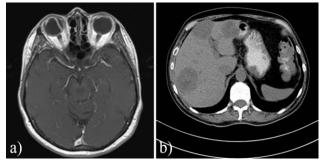

Figure 2. a) CT exam showing bilateral endophthalmitis with orbital cellulitis and retinal detachment in the RE; b) abdominal CT exam showing multiple hepatic abscess in the same patient

In both subgroups, the therapeutic approach combined 2 or 3 antibiotics from different classes (vancomycin, third generation cephalosporins, aminoglycosides, and/or ciprofloxacin). In cases of bacterial resistance to cephalosporins, a carbapenem was used by intravenous route. In 12 cases, metronidazole or piperacillin/ tazobactam was added for anaerobic pathogens. General fluconazole was administrated in 28 (50%) patients, with not significant differences between the two subgroups (40% vs 66.6%, p=0.08), in cases when the fungal etiology was proven, or could not be excluded based on anamnesis and clinical features.

Local therapy consisted of frequent topic administration of 2-3 antibiotics, steroids, cycloplegics, and antiglaucomatous eye-drops in case of ocular hypertonicity. Intravitreal injections were used in 32 (57.1%) cases, with no significant differences between the two subgroups (p=0.44), and were associated with better outcome (p=0.03). Intravitreal drugs used were ceftazidime 2.25 mg/0.1 mL +/- vancomycin 1–2 mg/0.1 mL+/- amikacin 0.4 mg/0.1 mL, repeated according to clinical evolution at 48-72 hours, with a mean number 3.1 ± 1.2 administrations. Vitrectomy was performed in 18 cases (32.1%), with slightly higher number of cases in the COVID-19 pandemic group (37.5% vs 25%, p=0.32).

In most cases, the vision was severely impaired by retinal detachment, persistent vitreous floaters, cataract, pupillary seclusion. The outcomes were similar in the two study subgroups in terms of mean hospital stay (p=0.06), and rate of evisceration or enucleation (p=0.17; Table 3).

Table 3. Outcomes in patients with acute endophthalmitis	
included in the study	

Outcomes	Total group (n=56)	COVID-19 pandemic group (n=32)	Pre- pandemic group (n=24)	p-value			
Evisceration/ Enucleation	10 (17.8%)	4 (13.33%)	6 (25%)	0.17			
Final BCVA ≥0.1 CF HM LP No LP	8 (14.2%) 11 (19.6%) 5 (8.9%) 7 (12.5%) 15 (26.7%)	2 (6.25%) 7 (21.8%) 3 (9.3%) 4 (12.5%) 12 (37.5%)	6 (25%) 4 (16.6%) 2 (8.3%) 3 (12.5%) 3 (12.5%)	0.001*			
Death	1 (1.7%)	1 (3.1%)	0	0.67			
Hospital stays	13.1 (± 4.62)	14.0 (± 5.88)	11.0 (± 5.11)	0.06			
Footnote: * sta	Footnote: * statistically significant						

Footnote: * statistically significant

The final visual acuity was worse in the Covid-19 pandemic (p=0.001). This may be explained by the differences in etiology between the two subgroups. In prepandemic group, there were more exogenous and postoperative endophthalmitis, while endogenous endophthalmitis was more frequent in the COVID-19 pandemic group, usually associated with poorer outcomes, due to more virulent organisms, immunocompromised host, and delay in diagnosis [3,4].

Discussions

Covid-19 pandemic was a major challenge for national healthcare systems and it had significantly the ophthalmology practice [11,13,14]. Repeated lockdown periods led to disruptions in ophthalmological appointments and limited accessibility. In our study, two patients presented recent COVID-19 infection. Although Sars-Cov 2 infection was reported to produce self-limited ocular manifestations, several reports showed an increase rate of endophthalmitis during Covid-19 pandemic [9-11].

Multiple mechanisms were taken into consideration to explain this finding. The mask wearing was considered by some authors to possibly increase risk of endophthalmitis after intravitreal injections, theoretically, through an upward direction of exhaled vapors toward the periocular area [15], other authors did not confirm this finding [16,17], emphasizing upon the importance of respecting the specific measure to increase perioperative patient's safety [18].

Several case-series raised the concern of increased rate of endogenous endophthalmitis in Covid-19 patients or in the post- Covid period, probably related to persistent immune suppression after Sars-Cov-2 infection, prolonged corticoid therapy and catheter wearing in severe cases [19-22]. We noticed in the pandemic group, for the first time cases of hypervirulent Klebsiella pneumoniae (hv Kp) endogenous endophthalmitis, with hepatic abscess in persons not previously known with any predisposing gastrointestinal condition. This new pathologic encounter was first reported in South East Asia 30 years ago, with worldwide dissemination of the hypervirulent strains of Klebsiella pneumoniae in the recent years [23-25]. In a single center study of Agi et col. [19], Klebsiella pneumoniae endogenous endophthalmitis was associate din 80% of cases with preceding COVID-19 infection, leading to the supposition that it may signal a new risk factor for KEE [19]. Other authors reported an increase incidence of fungal endophthalmitis in post-covid period [20-22].

Comparative statistical analysis showed a significant higher number of cases associated with systemic inflammatory reaction in the pandemic period, compared to the pre-pandemic group. This finding may be correlated with the higher incidence of endogenous endophthalmitis during the same period, taking into account that usually exogenous endophthalmitis is associated with a less significant systemic response [26]. Catheter bearing patients, either due to chronic renal disease or neoplastic diseases were more frequent associated with the endogenous endophthalmitis, due to multiple mechanisms including the existence of an entry site and disorders in immunity and defense mechanisms [27-29].

Another interesting finding is that, although only 8 (16.3%) patients were previously known with diabetes mellitus, with no significant differences between the 2 subgroups (p=0.44, Table 1), we found high a jeun glycemic values in 23 (44%) patients at admission, most of them belonging to COVID-19 pandemic subgroup (19 patients; 59.3%; p<0.001). Multiple studies showed solid evidences that diabetes mellitus is a significant risk factor for endogenous endophthalmitis, and for adverse prognosis [30,31]. Chronic systemic inflammation and poor glycemic control lead to impaired immune response, altered fibrin

network structure, while microvascular retinal damages favor increased capillary permeability [32-34]. One explanation may be related to the COVID-19 pandemic lockdown effects on the general population health, by delaying the regular check-ups on ambulatory basis [35-37]. Moreover, there are evidences for overall increased risk of new-onset both type 1 and type 2 diabetes (T2D) following COVID-19 infection [38-40].

Conclusions

During Covid-19 pandemic, there were specific changes in clinical characteristics and outcomes of acute endophthalmitis, including increased rate of endogenous endophthalmitis, delayed presentations, and poorer final visual acuity. Early diagnosis and prompt initiation of large spectrum antibiotherapy are essential to preserve vision.

Compliance with ethical standards

Any aspect of the work covered in this manuscript has been conducted with the ethical approval of all relevant bodies and that such approvals are acknowledged within the manuscript. Informed consent was obtained from all subjects involved in the study.

Conflict of interest disclosure

There are no known conflicts of interest in the publication of this article. The manuscript was read and approved by all authors.

References

- Sadiq MA, Hassan M, Agarwal A, et al. Endogenous endophthalmitis: diagnosis, management, and prognosis. *J Ophthalmic Inflamm Infect*. 2015;5(1):32. doi:10.1186/s12348-015-0063-y
- Kernt M, Kampik A. Endophthalmitis: Pathogenesis, clinical presentation, management, and perspectives. *Clin Ophthalmol*. 2010; 4:121-135. Published 2010 Mar 24. doi:10.2147/opth.s6461
- Sheu SJ. Endophthalmitis. Korean J Ophthalmol. 2017;31(4):283-289. doi:10.3341/kjo.2017.0036
- Kuo G, Yen CL, Lu YA, et al. Clinical and visual outcomes following endogenous endophthalmitis: 175 consecutive cases from a tertiary referral center in Taiwan. J Microbiol Immunol Infect. 2022; 55(1):114-122. doi:10.1016/j.jmii.2021.01.010
- Gajdzis M, Figuła K, Kamińska J, Kaczmarek R. Endogenous Endophthalmitis-The Clinical Significance of the Primary Source of Infection. *J Clin Med.* 2022;11(5):1183. Published 2022 Feb 23. doi:10.3390/jcm11051183
- H Fortes B, D Tailor P, T Xu T, A Churchill R, R Starr M. Clinical Characteristics and Outcomes of Endophthalmitis Before and During the COVID-19 Pandemic. *J Ophthalmic Vis Res.* 2023;18(3):289-296. Published 2023 Jul 28. doi:10.18502/jovr.v18i3.13777
- Abdelkader MFSO, Elshafei AMK, Nassar MM, Abu Elela MA, Abdallah RMA. Combined endophthalmitis and orbital cellulitis in patients with corona virus disease (COVID-19). J Ophthalmic Inflamm Infect. 2021;11(1):27. Published 2021 Sep 15. doi:10.1186/s12348-021-00258-y

- Khatwani PR, Goel NP, Trivedi KY, Aggarwal SV. Unveiling endophthalmitis post COVID-19 - A case series. *Indian J Ophthalmol*. 2021;69(10):2869-2871. doi:10.4103/ijo.IJO_1616_21
- Chaudhary S, Sitaula RK, Karki P, Joshi SN. Endogenous endophthalmitis in post-COVID-19 patients: a case report. *Ann Med Surg* (*Lond*). 2023;85(8):4137-4141. Published 2023 Jul 8. doi:10.1097/MS9.00000000001051
- Markan A, Dogra M, Katoch D, Tomar M, Mittal H, Singh R. Endogenous Endophthalmitis in COVID-19 Patients: A Case Series and Literature Review. *Ocul Immunol Inflamm.* 2023;31(6):1191-1197. doi:10.1080/09273948.2023.2192273
- 11. Riazi M. The Impact of COVID-19 on Ophthalmology Practice: Changes and Controversies in Endophthalmitis Risk. J Ophthalmic Vis Res. 2023;18(3):249-251. doi:10.18502/jovr.v18i3.13771
- 12. Results of the Endophthalmitis Vitrectomy Study. A randomized trial of immediate vitrectomy and of intravenous antibiotics for the treatment of postoperative bacterial endophthalmitis. Endophthalmitis Vitrectomy Study Group. *Arch Ophthalmol.* 1995;113(12):1479-1496.
- Serban D, Socea B, Badiu CD, et al. Acute surgical abdomen during the COVID-19 pandemic: Clinical and therapeutic challenges. *Exp Ther Med.* 2021;21(5):519. doi:10.3892/etm.2021.9950
- Dascalu AM, Tudosie MS, Smarandache GC, Serban D. Impact of the COVID-19 pandemic upon the ophthalmological clinical practice. *Rom J Leg Med*. 2020;28(1):96-100. doi:10.4323/rjlm.2020.96
- 15. Wen JC, McCannel CA, et al. Bacterial dispersal associated with speech in the setting of intravitreous injections. *Arch Ophthalmol.* 2011;129(12):1551-54. doi:10.1001/archophthalmol.2011.227
- 16. Karimi S, Nikkhah H, Mohammadzadeh A, et al. Intravitreal Injections and Face Masks: Endophthalmitis Risk Before and During the COVID-19 Pandemic. *J Ophthalmic Vis Res*. 2023;18(3):283-288. Published 2023 Jul 28. doi:10.18502/jovr.v18i3.13776
- Patel SN, Hsu J, Sivalingam MD, et al. The Impact of Physician Face Mask Use on Endophthalmitis After Intravitreal Anti-Vascular Endothelial Growth Factor Injections. *Am J Ophthalmol.* 2021;222: 194-201. doi:10.1016/j.ajo.2020.08.013
- 18. Serban D, Branescu CM, Smarandache GC, Tudor C, Tănăsescu C, Tudosie MS, Stana D, Costea DO, Dascălu AM, Spătaru RI. Safe surgery in day care centers: focus on preventing medical legal issues. *Rom J Leg Med*.2021;29(1):60-64. doi:10.4323/rjlm.2021.60
- 19. Agi N, Zarbin MA, Bhagat N. Klebsiella Endogenous Endophthalmitis During the COVID-19 Pandemic. J Vitreoretin Dis. 2023;7(4):316-321. doi:10.1177/24741264231170462
- 20. Shroff D, Narula R, Atri N, Chakravarti A, et al. Endogenous fungal endophthalmitis following intensive corticosteroid therapy in severe COVID-19 disease. *Indian J Ophthalmol*. 2021;69(7):1909-1914. doi: 10.4103/ijo.IJO_592_21
- 21. Fekri S, Khorshidifar M, Esfahanian F, Veisi A, Nouri H, Abtahi SH.
 Endogenous Fungal Endophthalmitis following COVID-19
 Hospitalization: Evidence from a Year-Long Observational Study. J Fr Ophtalmol. 2023;46(5):461-467. doi:10.1016/j.jfo.2022.12.002
- 22. Samanta R, Jayaraj S, Mittal SK, et al. Post-COVID-19 endogenous endophthalmitis case series and review of literature. *Indian J Ophthalmol*. 2023;71(12):3677-3683. doi:10.4103/IJO.IJO_3079_22
- 23. Grecescu ML, Grecescu M, Smarandache AM, et al. Klebsiella pneumoniae cryptogenic liver abscess and endophthalmitis – a case report and review of literature. *J Mind Med Sci.* 2021;8(2):330-335. doi:10.22543/7674.82.P330335

- 24. Brănescu C, Serban D, Dascălu AM, et al. Interleukin 6 and lipopolysaccharide binding protein - markers of inflammation in acute appendicitis. *Chirurgia (Bucur)*. 2013;108(2): 206-214.
- 25. Chung CY, Wong ES, Liu CCH, Wong MOM, Li KKW. Clinical features and prognostic factors of Klebsiella endophthalmitis-10-year experience in an endemic region. *Eye (Lond)*. 2017;31(11):1569-1575. doi:10.1038/eye.2017.92
- 26. Vaziri K, Schwartz SG, Kishor K, Flynn HW Jr. Endophthalmitis: state of the art. *Clin Ophthalmol*. 2015;9:95-108. Published 2015 Jan 8. doi:10.2147/OPTH.S76406
- Ham YR, Na KR. Endogenous Bacterial Endopthalmitis from Longterm Use of a Tunneled Cuffed Hemodialysis Catheter Infection. *Chonnam Med J.* 2018;54(2):129-130. doi:10.4068/cmj.2018.54.2.129
- Noditi A, Caragheorghe G, Stoleru S, Blidaru A, Bordea CI. Contralateral Prophylactic Mastectomy in Patients with Breast Cancer. *Chirurgia (Bucur)*. 2021;116(2 Suppl):73-83.
- Kuo G, Lu YA, Sun WC, et al. Epidemiology and outcomes of Endophthalmitis in chronic dialysis patients: a 13-year experience in a tertiary referral center in Taiwan. *BMC Nephrol.* 2017;18(1):270. Published 2017 Aug 16. doi:10.1186/s12882-017-0684-5
- Fometescu SG, Costache M, Coveney A, Oprescu SM, Serban D, Savlovschi C. Peritoneal fibrinolytic activity and adhesiogenesis. *Chirurgia (Bucur)*. 2013;108(3):331-340.
- 31. Altalhi R, Pechlivani N, Ajjan RA. PAI-1 in Diabetes: Pathophysiology and Role as a Therapeutic Target. *Int J Mol Sci.* 2021;22(6):3170. Published 2021 Mar 20. doi:10.3390/ijms22063170
- 32. Suceveanu AI, Mazilu L, Katsiki N, et al. NLRP3 Inflammasome Biomarker-Could Be the New Tool for Improved Cardiometabolic Syndrome Outcome. *Metabolites*. 2020;10(11):448. Published 2020 Nov 6. doi:10.3390/metabo10110448

- 33. Dascalu AM, Anghelache A, Stana D, Costea AC, Nicolae VA, et al. Serum levels of copper and zinc in diabetic retinopathy: Potential new therapeutic targets (Review). *Exp Ther Med.* 2022;23(5):324. doi: 10.3892/etm.2022.11253
- 34. Coburn PS, Wiskur BJ, Christy E, Callegan MC. The diabetic ocular environment facilitates the development of endogenous bacterial endophthalmitis. *Invest Ophthalmol Vis Sci.* 2012;53(12):7426-7431. Published 2012 Nov 1. doi:10.1167/iovs.12-10661
- 35. Cheng AYY, Harris S, Krawchenko I, et al. Impact of the COVID-19 Pandemic on Adults With Type 2 Diabetes Care and Clinical Parameters in a Primary Care Setting in Ontario, Canada: A Crosssectional Study. *Can J Diabetes*. 2023;47(4):345-351. doi: 10.1016/j.jcjd.2023.01.003
- 36. Weng TH, Chang HC, Chung CH, et al. Epidemiology and Mortality-Related Prognostic Factors in Endophthalmitis. *Invest Ophthalmol Vis Sci.* 2018;59(6):2487-2494. doi:10.1167/iovs.18-23783
- 37. Grigore A, Vatasescu-Balcan A, Stoleru S, Zugravu A, Poenaru E, Engi M, Coman OA, Fulga I. Experimental Research on the Influence of Ion Channels on the Healing of Skin Wounds in Rats. *Processes*. 2024;12(1):109. doi:10.3390/pr12010109
- Grigore A, Stoleru S, Zugravu A, et al. Experimental evaluation of the influence of amiodarone on wound healing, *Farmacia*, 2024;72(1): 234-242.
- 39. Khunti K, Aroda VR, Aschner P, et al. The impact of the COVID-19 pandemic on diabetes services: planning for a global recovery. *Lancet Diabetes Endocrinol.* 2022;10(12):890-900. doi:10.1016/S2213-8587(22)00278-9
- Groß R, Kleger A. COVID-19 and diabetes where are we now?. Nat Metab. 2022;4(12):1611-1613. doi:10.1038/s42255-022-00691-w