

2016

## Gastrointestinal stromal tumor (GIST) of the Treitz's angle– a very rare cause of high bowel obstruction

Mădălina Elena Tobă

*Titu Maiorescu University of Bucharest, Faculty of Medicine, madalinatoba@yahoo.co.uk*

Dan Florin Ungureanu

*Titu Maiorescu University of Bucharest, Faculty of Medicine, fdungureanu@gmail.com*

Lota Corina Georgescu

*Bucharest Oncology Institute, lota\_corina@yhoo.com*

Traian Pătrașcu

*Carol Davila University of Medicine and Pharmacy, Faculty of Medicine, patrascutraian@gmail.com*

Follow this and additional works at: <https://scholar.valpo.edu/jmms>



Part of the [Digestive System Diseases Commons](#), [Neoplasms Commons](#), and the [Surgery Commons](#)

---

### Recommended Citation

Tobă, Mădălina Elena; Ungureanu, Dan Florin; Georgescu, Lota Corina; and Pătrașcu, Traian (2016)

"Gastrointestinal stromal tumor (GIST) of the Treitz's angle– a very rare cause of high bowel obstruction," *Journal of Mind and Medical Sciences*: Vol. 3: Iss. 2, Article 11.

Available at: <https://scholar.valpo.edu/jmms/vol3/iss2/11>

This Case Presentation is brought to you for free and open access by ValpoScholar. It has been accepted for inclusion in *Journal of Mind and Medical Sciences* by an authorized administrator of ValpoScholar. For more information, please contact a ValpoScholar staff member at [scholar@valpo.edu](mailto:scholar@valpo.edu).

---

## **Gastrointestinal stromal tumor (GIST) of the Treitz's angle– a very rare cause of high bowel obstruction**

### **Cover Page Footnote**

This material is part of a larger retrospective study of a Ph.D. thesis, currently under development by Madalina Elena TOBA, Univ. assistant, MD, Ph.D. Candidate at the Carol Davila University of Medicine and Pharmacy, with Univ. Professor, MD, Ph.D., Traian PATRASCU as thesis coordinator. The thesis has the following title: "ALGORITHMS FOR DIAGNOSIS AND TREATMENT IN STROMAL GASTROINTESTINAL TUMORS (GISTs)". Also, the authors declare no conflicts of interest and received no funding for developing this publication.

## **Gastrointestinal stromal tumor (GIST) of the Treitz's angle— a very rare cause of high bowel obstruction**

<sup>1</sup>*Mădălina Elena Tobă*, <sup>1</sup>*Dan Florin Ungureanu*, <sup>2</sup>*Lota Corina Georgescu*, <sup>3</sup>*Traian Pătrașcu*

<sup>1</sup>Titu Maiorescu University of Bucharest, Faculty of Medicine, Department of Surgery, <sup>2</sup>Institute of Oncology Bucharest, <sup>3</sup>Carol Davila University of Medicine and Pharmacy, Department of Surgery

### **Abstract**

Gastrointestinal stromal tumors (GIST) are somewhat rare gastrointestinal tumors - approximately 1% to 3% incidence, but they are the most common mesenchymal neoplasms of the gastrointestinal tract. GISTs are usually found in the stomach or small intestine but can occur anywhere within the gastrointestinal tract, even in extremely uncommon locations like duodeno-jejunal flexure. Only 3% – 5% of GISTs are located in the duodenum and tumors occurring in the angle of Treitz are even rarer, most published studies being case reports. These tumors have a size ranging from small lesions to large masses and can cause digestive bleeding or high bowel obstruction.

This paper is a case presentation illustrating an emergency situation involving a high bowel obstruction caused by a small tumor with an unusual location in the Treitz's angle. A large percentage of duodenal GISTs are localized in the third and fourth part of the duodenum and may not be found through standard upper endoscopy; only the barium study of the upper gastrointestinal tract highlights the obstruction point. Preoperative diagnosis is difficult but non-invasive imaging techniques like ultrasonography and computed tomography of the abdomen can be helpful. Recently, targeted therapy with inhibitors of tyrosine kinase receptors (IMATINIB) has been introduced for the management of advanced and metastatic tumors. In our opinion the surgical resection with curative intent is the treatment of choice.

**Keywords:** Gastrointestinal stromal tumor (GIST), Treitz's angle, high bowel Obstruction, digestive bleeding, immunohistochemistry, CD 117



Corresponding author: Professor Dr. *Ungureanu Florin Dan*, M.D., PhD., Witting Clinical Hospital, 142-144 Plevnei Blvd., 010243, 6<sup>th</sup> District, Bucharest, Romania; e-mail: [fdungureanu@gmail.com](mailto:fdungureanu@gmail.com)

## **Introduction**

The first authors that coined the term GIST were Mazur and Clarke in 1983, referring to distinct mesenchymal tumors that lack features characteristic of smooth muscles differentiation (1). In 1998, Kindblom et al. demonstrated that the actual origin's cell of these tumors is a pluripotent mesenchymal stem cell programmed to differentiate into interstitial cells of Cajal, the gastrointestinal tract "pacemaker cells" - the cells responsible for initiating and coordinating gastrointestinal motility (2). The most important development that made GIST a unique clinical entity was the discovery of c-kit proto-oncogene in these tumors by Hirota and colleagues in 1998 (3). C-KIT has been demonstrated as a very specific and sensitive marker, with about 95% of GISTs express c-KIT.

Usually, GISTs appear in middle age, affecting males and females equally. They rarely occur in children or young adults, but when they do, an association with neurofibromatosis and Carney's triad (gastric stromal tumor, extra adrenal paraganglioma and pulmonary chordoma) has been noted (4).

A GIST can be located anywhere in the gastrointestinal tract. Small intestinal tumors occur in 20-30% of digestive tract tumors; duodenal tumors occur less than 5%. Tumors occurring in the angle of Treitz are even rarer, with most published studies being case reports (5). Most such cases occur sporadically, but some may occur in the context of a familial syndrome (Peutz-Jeghers

syndrome or Crohn's disease) (6). Patients with duodenal GIST have the symptoms such as abdominal pain, iron-deficiency anemia, gastrointestinal bleeding, or vomiting caused by an obstruction. A tumor of the angle of Treitz may also be an incidental finding during clinical examination.

Limited surgical resection or pancreaticoduodenectomy is the treatment of choice (7). Most tumors located at the angle of Treitz are gastrointestinal stromal tumors (GISTs) and only a few are adenocarcinomas.

From our broad experience with tumors located at the level of Treitz angle (10 cases reported so far), we selected this one for detailed analysis as it manifested as a GIST during immunochemistry exams. Although the surgical approach was optimal and the general outcome positive, this type of tumor poses challenges for the surgeon and raises several interesting points for discussion.

## **Material and Methods**

This paper presents the case of a female patient, G.S., 54 years old, who was admitted to our clinic, Witting Clinical Hospital, General Surgery Department, for persistent abdominal pain in the epigastrium and left hypochondrium associated with asthenia, pallor of skin, weight loss of about 5 kg.; symptoms occurred within the past 6 months. These symptoms were accompanied in the last 16 hours by nausea and vomiting. The patient's history was negative for alcohol, tobacco, or illicit drug use

and her family history was unremarkable. The patient had no surgical history and was under treatment for hypertension (maximum value 195/110 mmHg) with Bisoprololum 10mg (1 tablet daily), Quinalaprilum 10 mg (2 tablets daily), and Acetylsalicylic Acidum 75 mg (1 tablet daily).



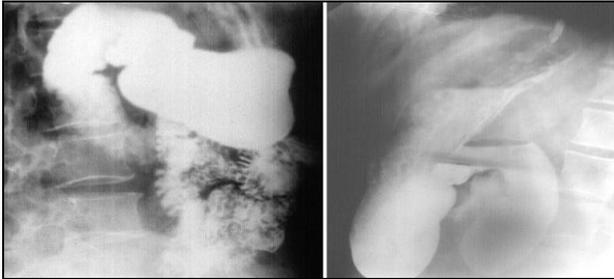

**Figure 1.** Barium study of the upper gastrointestinal tract filling defect of the fourth portion of the duodenum with dilated stomach and duodenum proximal to the site of obstruction and gastroesophageal reflux without radiological signs of hiatal hernia.

On physical examination the patient was found under weight, pale and with tachycardia (pulse rate – 110/min, blood pressure – 130/85 mmHg; the belly was mobile with respiratory movements, painful spontaneous and on palpation in epigastrium, without palpable mass; auscultation revealed normal bowel sounds and the bowel was preserved. Rectal exam was normal.



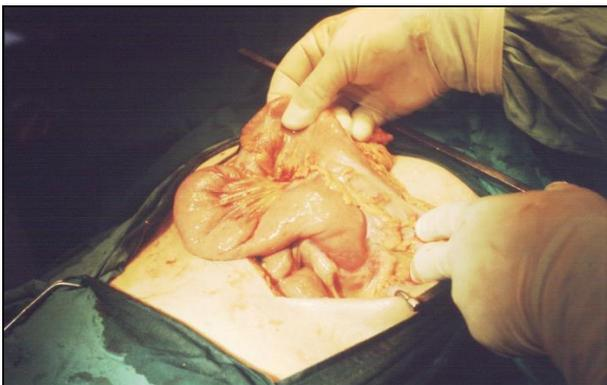

**Figure 2.** Intraoperative image 2 cm. diameter circumscribed mass in the fourth part of duodenum, developed in the lumen, with important distension of the stomach and duodenum

Blood tests revealed a hemorrhagic anemia (Hgb = 8,2 gm/dl, Hct = 29,9% and MCV, MCH, MCHC in low levels), iron deficiency (serum iron = 36 mcg/dl), positive fecal occult blood test, slightly altered kidney function (BUN = 60 mg/dl, Creatinine = 1,34 mg/dl); other blood tests were within normal limits, including the levels of tumor markers (CEA, CA 19–9,  $\alpha$ -fetoprotein).

After nasogastric tube positioning, the upper endoscopy revealed dilated hypotonic stomach and duodenum with lesions of erosive gastritis and duodenitis. Using barium study of the upper gastrointestinal tract, we found a filling defect of the fourth portion of the duodenum, with dilated stomach and duodenum proximal to the site of obstruction; we also found gastroesophageal reflux without radiological signs of hiatal hernia (Figure 1). Ultrasonography and CT scan showed no metastases.

Surgery was recommended after correcting the anemia and electrolyte balance. A midline laparotomy was chosen, revealing a tumor of about 2 cm in diameter, with a circumscribed mass shape was found at the fourth part of the duodenum, developed mostly in the lumen, with extensive mesenteric fibrosis in the near of the Treitz' angle and important distension of the stomach and duodenum. No macroscopic involvement of regional lymph nodes or liver and no direct invasion of the pancreas had occurred (Figure 2).

The tumor was resected with 5 cm of uninvolved duodenal margins, and an end-to-side

anastomosis was performed between the descending duodenum and the proximal jejunum (Figure 3). Access to the third and fourth part of the duodenum was gained by complete mobilization of the Treitz's angle from the left side of the proximal jejunum to the right side of the angle, by cutting the ligament of Treitz.

The histological examination of the specimen demonstrated an intramural small tumor - 2 cm in diameter with intraluminal growth and obstruction. The final diagnosis was a high-grade ulcerated GIST with classic spindle cells, clear resection margins and no lymph node invasion (Figure 4). Mitotic activity was 12/50 on HPF (High-Power Fields). Ki67 proliferation marker labels 10% of the nuclei (Figure 5).

Immunohistochemistry was positive for CD117/c-kit and CD34 immunomarkers (Figure 6) and negative for desmin, vimentin, muscle-specific actin, smooth muscle actin, S-100protein and neuron-specific enolase.

The patient's postoperative course passed without any problems. An oncologist colleague started adjuvant treatment with inhibitors of tyrosine kinase receptors – IMATINIBMESYLATE 400mg once daily for 2 years.

The patient is disease-free after a 1.5 year follow-up. A recent barium gastrointestinal follow up study demonstrated a widely patent anastomosis with a normal mucosal pattern between the proximal duodenum and jejunum (Figure 7) and ultrasoundsonography and CT scan do not highlight pathological lesions.



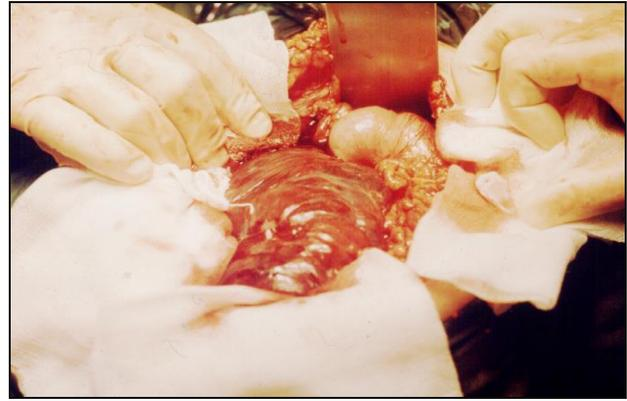

**Figure 3.** Intraoperative image after resection of the tumor, the end-to-side anastomosis between the descending duodenum and the proximal jejunum

### Discussion

The maximum incidence places GIST at gastric level (50% - 70%) and small intestine (20%-30%), being followed by colon and rectal locations (10%), epi-ploon and mesenteric areas, esophagus (5%) and retroperitoneal space (5%). As already pointed out, duodenal tumors occur less than 5%, and tumors occurring in the angle of Treitz are even rarer (5).

The epidemiology of GISTs cannot be completely estimated. The average age of patients with GISTs is 53 years and only 5% are under the age of 30. Duodenal GISTs commonly involve the second part of the duodenum followed by the third, fourth, and first part (8).

Duodenal GISTs are relatively small in size, with the median reported to be 4 cm in contrast to the median of gastric and small intestinal GISTs of 6 to 7 cm, respectively. Duodenal GISTs that are detected early when they are smaller are amenable to relatively minor resection or excisional surgery. They may also have a favorable prognosis in comparison to GISTs from other sites of the gastrointestinal tract (8).



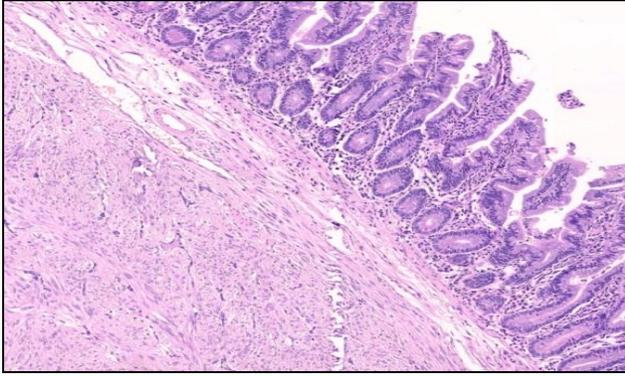

**Figure 4.** Microscopic finding bundles of spindle cells with elongated nuclei and significant mitotic activity (H & E staining; 100x optical magnification)



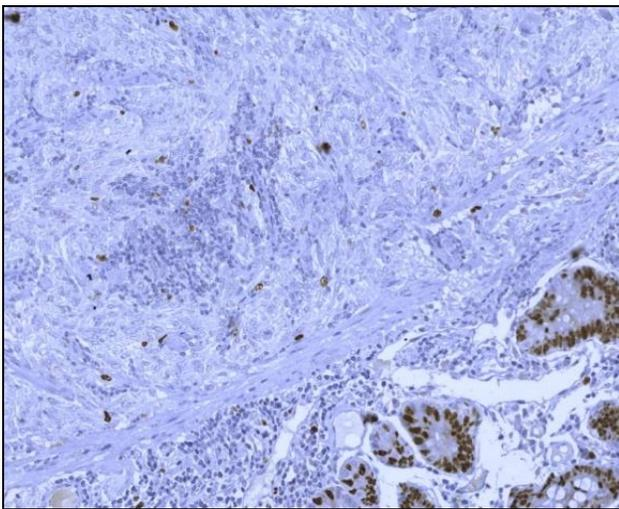

**Figure 5.** Microscopic finding exhibiting a positive immunohistochemistry for Ki 67 (Ki67 staining; 40x optical magnification)

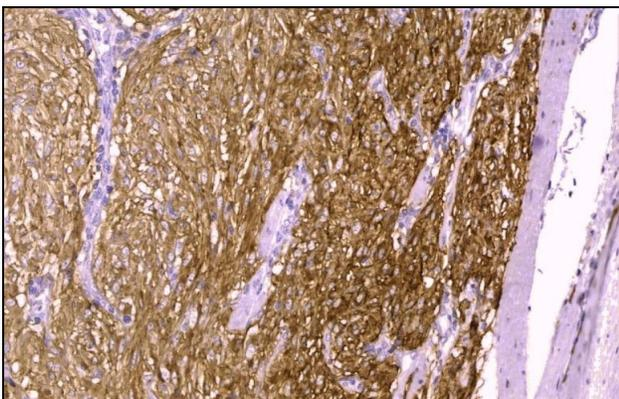

**Figure 6.** Microscopic finding immunohistochemistry exhibiting a strong positive for CD117 (CD117 staining; optical magnification of 40x).

Patients with duodenal GIST have the symptoms that may include abdominal pain, iron-deficiency anemia, gastrointestinal bleeding, obstructive jaundice, palpable mass or vomiting caused by an obstruction. In our case, a high bowel obstruction was caused by the tumor with location in the Treitz's angle, but we note a previous six month evolution of gastrointestinal bleeding and iron-deficiency anemia. A tumor of the angle of Treitz may also be an incidental finding.

A large percentage of duodenal GISTs are localized in the third and fourth part of the duodenum and may not be found through standard upper endoscopy. Intraluminal growth is visualized on barium radiography as a distinct, smooth filling defect; ulceration or depression at the peak of the protrusion can be observed. Endoscopic ultrasound is helpful when the tumors are submucosal or arise from an intramural or extramural structure (9, 10). CT scan and MRI are the optimal imaging tests for description of the primary lesion, the local extension, and metastasis.

Surgical treatment represents one of the most efficient approaches to cure a GIST. The possibility of a real, life-saving resection gives these types of tumors a positive overall prognosis. This trend for a positive outcome remains even when there is local spread to adjacent organs if a true radical and complex excision is performed during the initial surgery. However, this is not the case for a GIST that has already become metastatic; a different clinical outcome should be expected, with a very low survival rate.



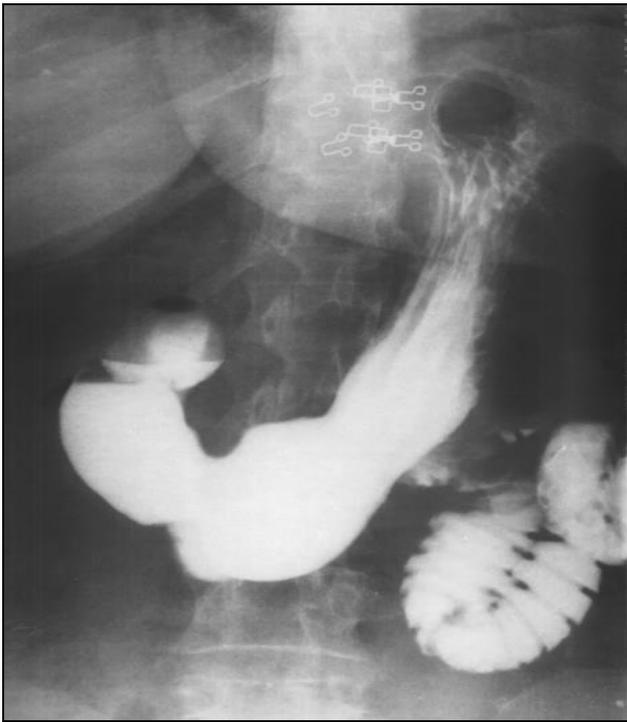

**Figure 7.** Follow-up barium study of the upper gastrointestinal tract widely patent anastomosis with a normal mucosal pattern between the proximal duodenum and jejunum

The tumor relapse rate or the possibility of a metastatic behavior occurs in about 50% of cases, even if radical excision of the primary tumor is performed; the responsible factors include: tumor fracture during intraoperative manipulation or performing a palliative resection or even a sub-standard so-called extended resection, with remnant margins positive for tumoral traces.

Primary tumor resection allows for a survival rate of about one year from the main surgery, and the main sites for tumoral relapse are the liver, the great omentum and the peritoneal surface. The basic rules of classic oncologic surgery should be applied with the utmost attention, such as tumoral-free remnant margins, a monolith-like dissection that takes into the same block the primary

tumor and its local spread to the nearby organs, avoidance of the peritoneal pollution with tumor debris, and minimizing the lymphatic resection, since these tumors do not take the lymphatic route for a wide metastatic spread.

All GISTs are considered as malignant, even the intramural with a diameter of less than 2 cm, and therefore should be resected; in this regard, a laparoscopic approach is allowed.

The evolution of GIST tumors has been estimated, based on studies considering a combination of clinical and anatomo-pathological factors. Strong evidence demonstrates these tumors are influenced by their location within the digestive tract. Thus, the tumors located at the level of the small bowel tend to develop a malignant action more frequently than gastric tumors, and tumors developing at the level of the colon or rectum tend to display a more metastatic behavior. Some studies, based on a large scale clinical research, point out some markers for a severe prognosis: aneuploidy (proven by the means of flux-cytometry): size of the tumor, coagulation based necrosis, a low score for Ki67 marker and peritoneal spreading during the initial surgery (11, 12).

At the time of their first diagnosis, almost 25%-30% of all GISTs are malignant as the feature secondary metastasis (most often at the level of liver) or are spread locally. As malignant evolution is unpredictable and benign development is less likely, the rest of the tumors have been approached with different levels of medical aggression.

In surgical practice, when we discuss the risk of aggressivity, we take into consideration both the size of the tumor and its mitotic index. Therefore we now recognize GISTs that are rated as very low, low, intermediate, or high risk of aggression, based on their potential of developing metastases and relapse (13).

Benign characteristics of these tumors are: a size less than 5 cm of the tumor, a low mitotic index of less than 5 mitoses per 20 High Power Field, Nikon technology, a 40x optical magnification, a 10x objective. The mitotic index is interpreted in close relationship with the cellular type, nuclear modifications, and cellularity.

Targeted therapy with inhibitors of tyrosine kinase receptors (IMATINIB) has been introduced for the management of advanced and metastatic tumors. Primary resistance of these tumors to the Imatinib™ is noted at about 5%, and secondary resistance develops due to some second-stage mutations of the tirozin-kinazic receptor (14-16); a possible way to work around this problem is to increase the 24 hr dosage or the surgical intervention to remove the remnant tumor. Some authors cite partial clinical resistance with a remission of a tumor clone while other tumors yet develop.

Sometimes simple resection with a free margin of about 2 cm provides the edge necessary to defeat the malignant evolution of a case and provide full recovery with no relapse at the 5-year mark.

## **Conclusions**

Based on our experience, the reasons behind the rarity of gastrointestinal stromal tumors could reside in one or all the following: the high speed of the digestive transit, the alkaline pH of the small bowel, the reduced bacterial population diversity and concentration in the small bowel, less aggressive liquid content of the small bowel, high concentration of IgA at this level, with a proven local protective role and, finally, a high content of benzipren-hidroxyylaze enzyme with high anticarcinogenetic potential.

Surgical resection is the primary treatment for GIST tumors and the only therapy offering a chance of cure, although there is evidence that IMATINIB-based therapy has significant potential.

GISTs located at the level of duodenum appear slow-growing and exhibit a limited propensity for both metastatic and local spread; such favorable biologic characteristics mandate an aggressive surgical approach to this disease, aimed at complete tumor excision with negative histologic margins.

The location and histology of the tumors permitted a pancreas-preserving segmental duodenectomy, a real benefit for a tumor located at the level of Treitz's angle, the operative approach chosen allowing the patient to develop very well in the postoperative stage with a general favorable outcome in the long term.

One of the goals of this paper was to showcase an extremely rare tumor located at an extremely rare level of the small bowel that could well end up in a diagnosis trap. Also, the rarity of

these cases, their evolutive particularities, survival rate, the histopathological or immunohistochemistry aspects, and the therapeutic plan are points of equal interest for this study as well.

### **Acknowledgments:**

This material is part of a larger retrospective study of a Ph.D. thesis, currently under development by Madalina Elena TOBA, Univ. assistant, MD, Ph.D. Candidate at the Carol Davila University of Medicine and Pharmacy, with Univ. Professor, MD, Ph.D., Traian Pătrașcu as thesis coordinator. The thesis has the following title: “Algorithms for Diagnosis and Treatment in Stromal Gastrointestinal Tumors (GISTs)”. Also, the authors declare no conflicts of interest and received no funding for developing this publication.

### **ACRONYMS AND ABBREVIATIONS**

GISTs: Gastrointestinal stromal tumors

GI: Gastrointestinal

CD 117/c-kit: Cluster of differentiation 117/protocogene c-kit

CD 34: Cluster of differentiation 34

KIT: Tyrosine-protein kinase

CA 19–9: Carbohydrate antigen 19–9

CEA: Carcinoembryonic antigen

PDGFRa: Platelet-derived growth factor receptor

CT scan: Computer tomography scan

MRI: Magnetic resonance imaging

### **References**

1. Mazur MT, Clark HB. Gastric stromal tumors. Reappraisal of histogenesis. *The American Journal of Surgical Pathology* 1983; 7(6): 507-19.
2. Kindblom LG, Remotti HE, Aldenborg F, Meis-Kindblom JM. Gastrointestinal pacemaker cell tumor (GIPACT): gastrointestinal stromal tumors show phenotypic characteristics of the interstitial cells of Cajal. *The American Journal of Pathology* 1998; 152(5): 1259-69.
3. Hirota S, Isozaki K, Moriyama Y, Hashimoto K, Nishida T, Ishiguro S, Kawano K, Hanada M, Kurata A,. Gain-of-function mutations of c-kit in human gastrointestinal stromal tumors. *Science* 1998; 279(5350): 577-80.
4. Miettinen M, Sarlomo-Rikala M, Lasota J. Gastrointestinal stromal tumors: Recent advances in understanding of their biology. *Human Pathol.* 1990; 30(10): 1213-20.
5. Maglio R, Valabrega S, Ramacciato G. Duodenal carcinoma at ligament of Treitz. Case report and review of the literature. *Il Giornale di Chirurgia.* 2012; 33(5): 179-81.
6. Xie YB, Liu H, Cui L, Xing GS, Yang L, Sun YM, Bai XF, Zhao DB, Wang CF, Tian YT. Tumors of the angle of Treitz: a single-center experience. *World Journal of Gastroenterology.* 2014; 20(13): 3628-34.
7. De Vogelaere K, Van De Winkel N, Aerts M, Haentjens P, Spitali C, Van Loo I, et al. Surgical

- management of gastrointestinal stromal tumours: a single centre experience during the past 17 years. *Acta chirurgica Belgica*. 2014; 114(3): 167-73.
8. Mokhtare M, Taghvaei T, Tirgar Fakheri H. Acute bleeding in duodenal gastrointestinal stromal tumor. *Middle East Journal of Digestive Diseases*. 2013; 5(1): 47-51.
  9. Araujo T, Castro-Pocas F, Santos M, Coelho A, Lago P, Pedroto I. Endoscopic ultrasound, GIST, and ovarian cancer. *International Journal of Colorectal Disease*. 2015; 30(7): 991.
  10. Tsuji Y, Kusano C, Gotoda T, Itokawa F, Fukuzawa M, Sofuni A, et al. Diagnostic potential of endoscopic ultrasonography-elastography for gastric submucosal tumors: A pilot study. *Digestive endoscopy: Official Journal of the Japan Gastroenterological Endoscopy Society*. 2016; 28(2): 173-8.
  11. Ungureanu FD. *Curs de Chirurgie*. In: Titu Mairescu Editor. *Patologia chirurgicala a esofagului Patologia chirurgicala a intestinului subtire, 1*. Bucharest 2012. p. 145-53.
  12. de Oliveira RP, Portari Filho PE, Iglesias AC, de Oliveira CA, Pannain VL. Comparative study of the different degrees of risk of gastrointestinal stromal tumor. *Revista do Colegio Brasileiro de Cirurgioes*. 2015; 42(1): 32-6.
  13. Agaimy A. Gastrointestinal stromal tumors (GIST) from risk stratification systems to the new TNM proposal: more questions than answers? A review emphasizing the need for a standardized GIST reporting. *International Journal of Clinical and Experimental Pathology*. 2010; 3(5): 461-71.
  14. Das D, Ganguly S, Deb AR, Aich RK. Neoadjuvant imatinib mesylate for advanced primary and metastatic/recurrent gastrointestinal stromal tumour (GIST). *Journal of the Indian Medical Association*. 2013; 111(1): 21-3.
  15. DeMatteo RP, Ballman KV, Antonescu CR, Corless C, Kolesnikova V, von Mehren M, McCarter MD, Norton J, Maki RG, Pisters PW, Demetri GD, Brennan MF, Owzar K; American College of Surgeons Oncology Group (ACOSOG) Intergroup Adjuvant GIST Study Team for the Alliance for Clinical Trials in Oncology. Long-term results of adjuvant imatinib mesylate in localized, high-risk, primary gastrointestinal stromal tumor: ACOSOG Z9000 (Alliance) intergroup phase 2 trial. *Annals of Surgery*. 2013; 258(3): 422-9.
  16. Garcia del Muro X. Nilotinib, imatinib, and GIST therapy. *The Lancet Oncology* 2015; 16(5): 483-4.